

## Carotid Duplex Report

**Patient Name:** MURRELL, JANICE  
**DOB:** 18-Jul-53

**Physician:** RASOTGI  
**Exam Date:** 3-Aug-23

<b>Right</b>	<b>ICA</b>	<b>CCA</b>
<b>*PSV:</b>	<b>47</b>	<b>55</b>
<b>*EDV:</b>	<b>13</b>	<b>14</b>
<b>RICA STENOSIS:</b>	<b>20 - 49%</b>	



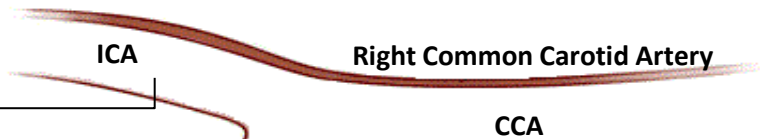

<b>Left</b>	<b>ICA</b>	<b>CCA</b>
<b>*PSV:</b>	<b>47</b>	<b>48</b>
<b>*EDV:</b>	<b>12</b>	<b>14</b>
<b>LICA STENOSIS:</b>	<b>&lt; 20%</b>	



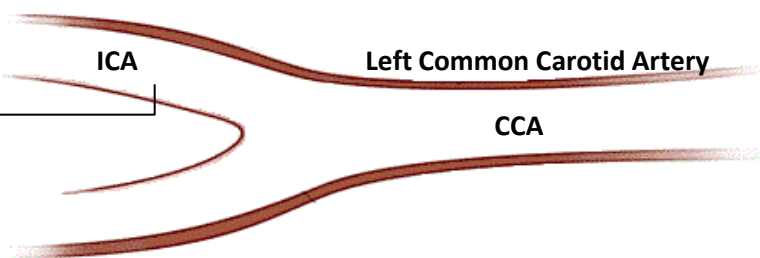

**Left Vertebral Artery**  
**Velocity:** 32  
**Direction:** Antegrade

**Right Vertebral Artery**  
**Velocity:** 40  
**Direction:** Antegrade

**Vertebral Artery**



COMMENT: Dynamic ultrasound scanning of the neck was performed with carotid duplex (Doppler & B-Mode ultrasound) arterial analysis including color flow and spectral analysis; Abnormal bilateral carotid duplex ultrasound exam. Significant plaque found in LEFT Carotid Artery; Moderate plaque found in RIGHT Carotid Artery; Screening Carotid Doppler indicates hemodynamically significant stenosis within the left carotid system. Suggest full Carotid Doppler examination to further evaluate for severity of stenosis.

Physicians Signature: \_\_\_\_\_



